

Welcome to Part I



CopaVin

Leaders in Specialized
Medical Training

Sclectrotherapy Training Program



When you are not properly trained

This is what happens

Case No 1

What went wrong in this sclerotherapy ?

Indicated by the yellow arrows ?



Copavin Sclerotherapy Seminars

Case No 1 (Part A)

1

Answers : _____

2

Answers : _____



Case No 1

(Part B)

What went wrong in
this sclerotherapy ?

Indicated by the
yellow Circles ?





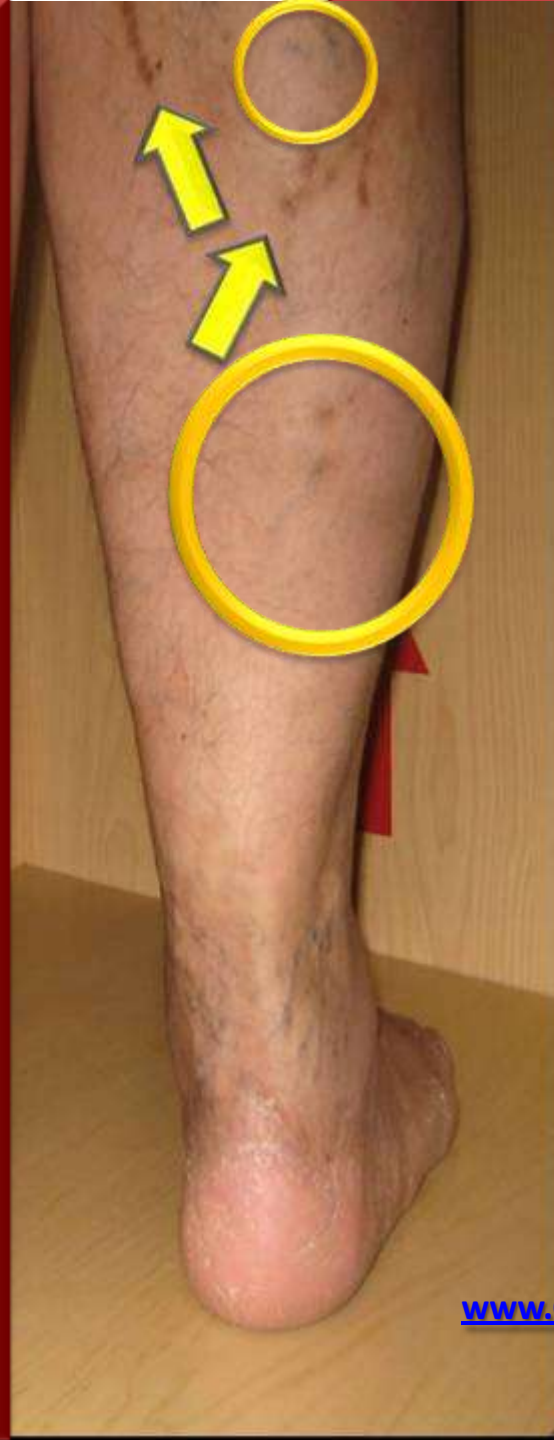

Copavin Sclerotherapy Seminars

Case No 1 (Part B)

3

Answers : _____





What went wrong ?

Base on the following photo
Please determine, which of
the 22
Injection technique
Were not applied





Copavin Sclerotherapy Seminars

Case No 2



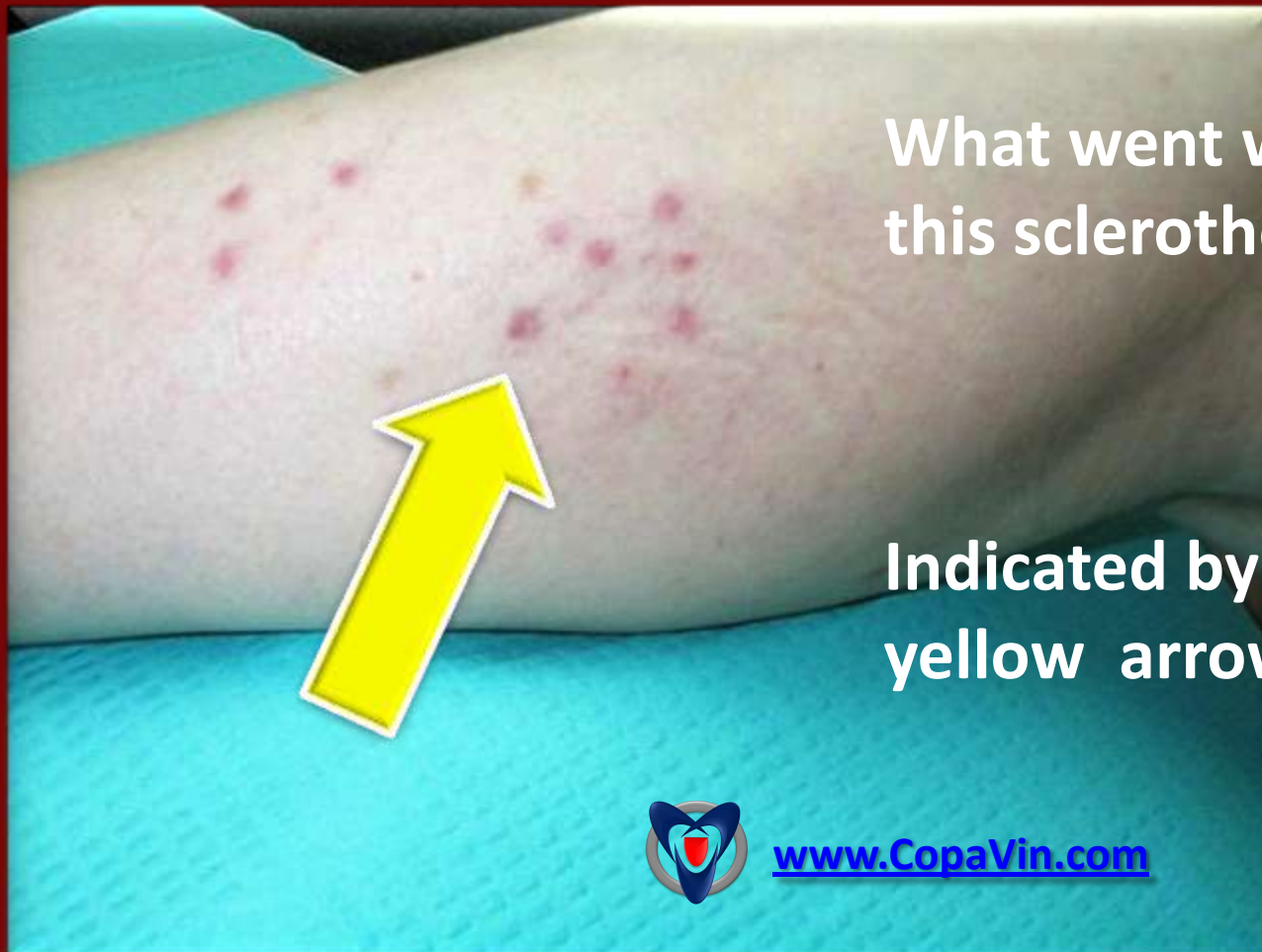

What went wrong in this sclerotherapy ?

Indicated by the yellow arrow ?



www.CopaVin.com



Copavin Sclerotherapy Seminars

Case No 2

4

Answers : _____





Copavin Sclerotherapy Seminars

Case No 3



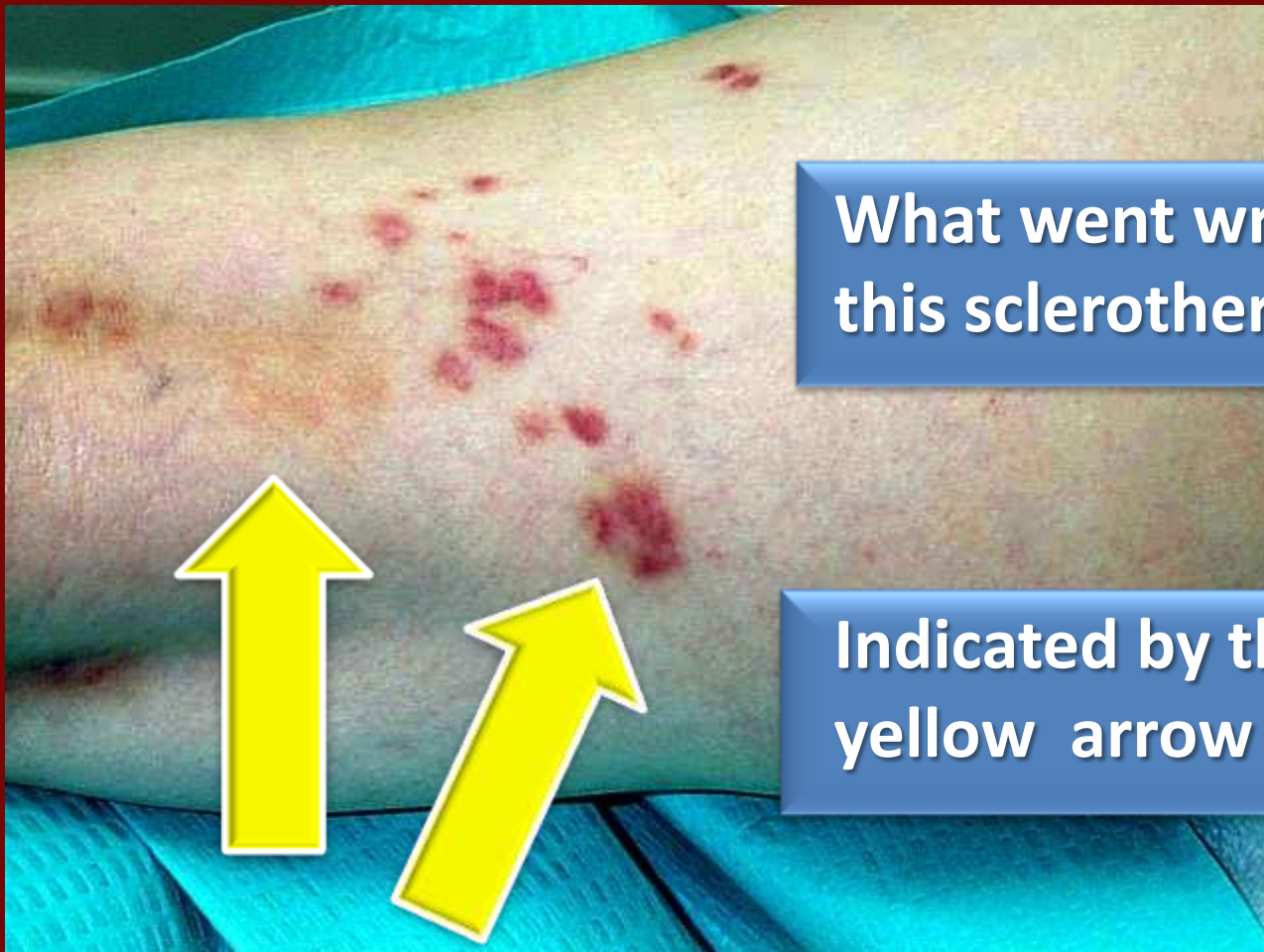

What went wrong in this sclerotherapy ?

Indicated by the yellow arrow ?



Copavin Sclerotherapy Seminars

Case No 3

5

Answers : _____





Copavin Sclerotherapy Seminars

Case No 4



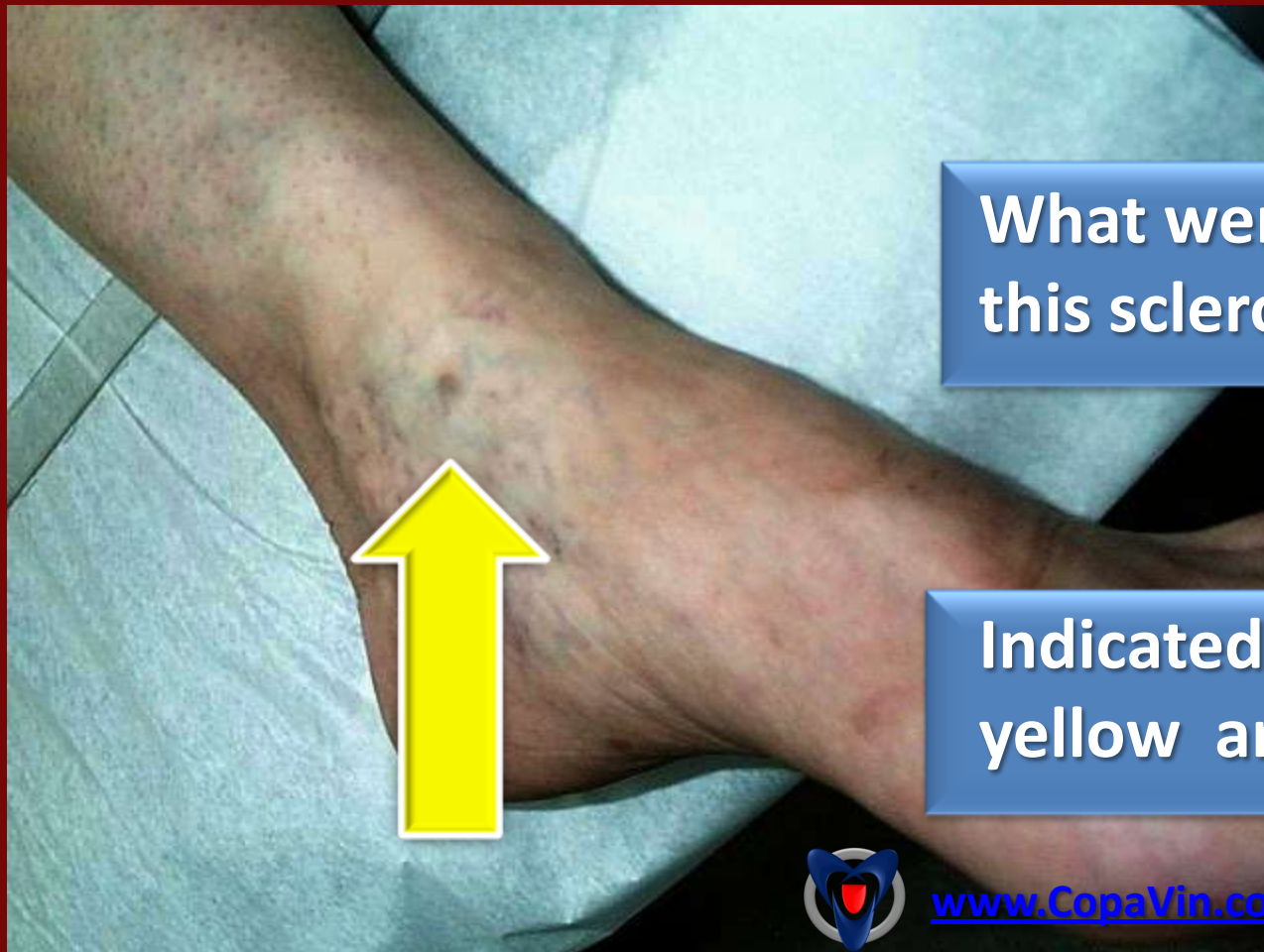

What went wrong in this sclerotherapy ?

Indicated by the yellow arrow ?





Copavin Sclerotherapy Seminars

Case No 4

5

Answers : _____





Copavin Sclerotherapy Seminars

Case No 5



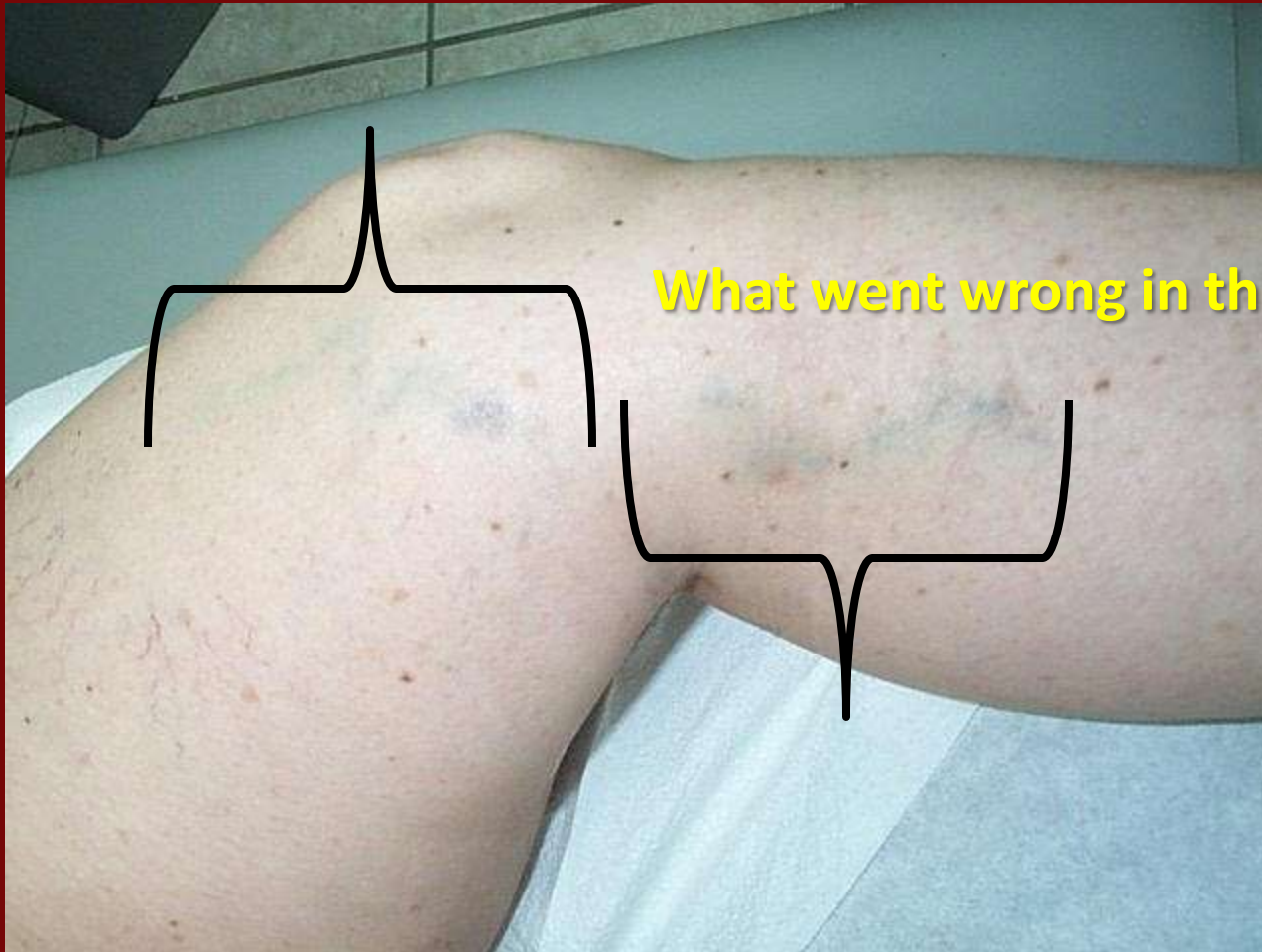

What went wrong in this sclerotherapy



Copavin Sclerotherapy Seminars

Case No 5

5

Answers : _____





Copavin Sclerotherapy Seminars

Case No 6

What went wrong in this sclerotherapy

**This was not there before
What happen ?**



Copavin Sclerotherapy Seminars

Case No 6

5

Answers :

Evaluate the following Sclerotherapy

To Determine

- ✓ Which areas are affected
- ✓ Study the Veins Anatomy
- ✓ Determine Potential Problems ,
- ✓ Evaluate, Conditions , Symptoms

Use our Computer System





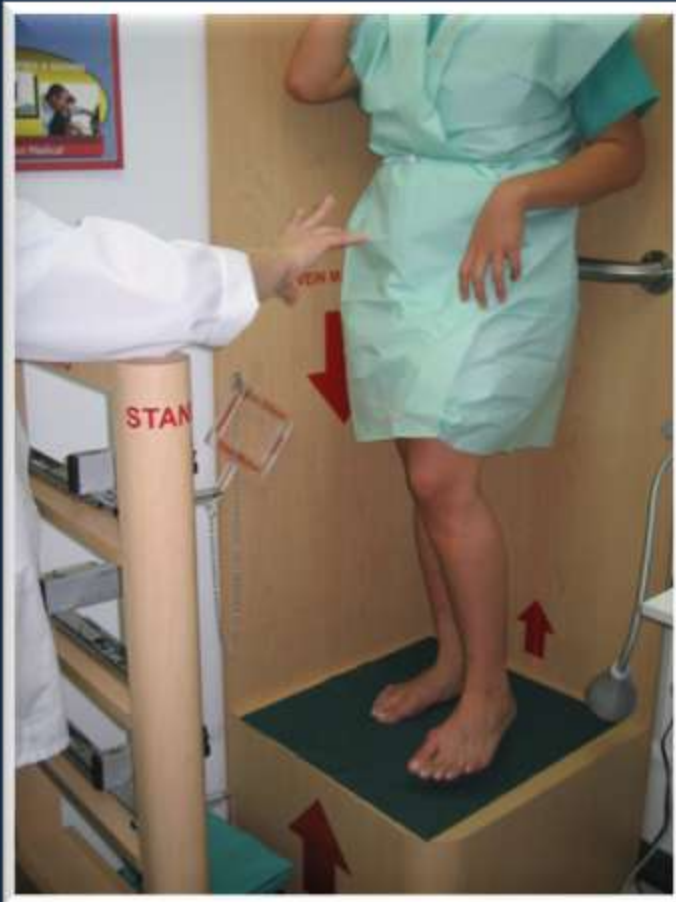

Case No 7

What went wrong in this sclerotherapy





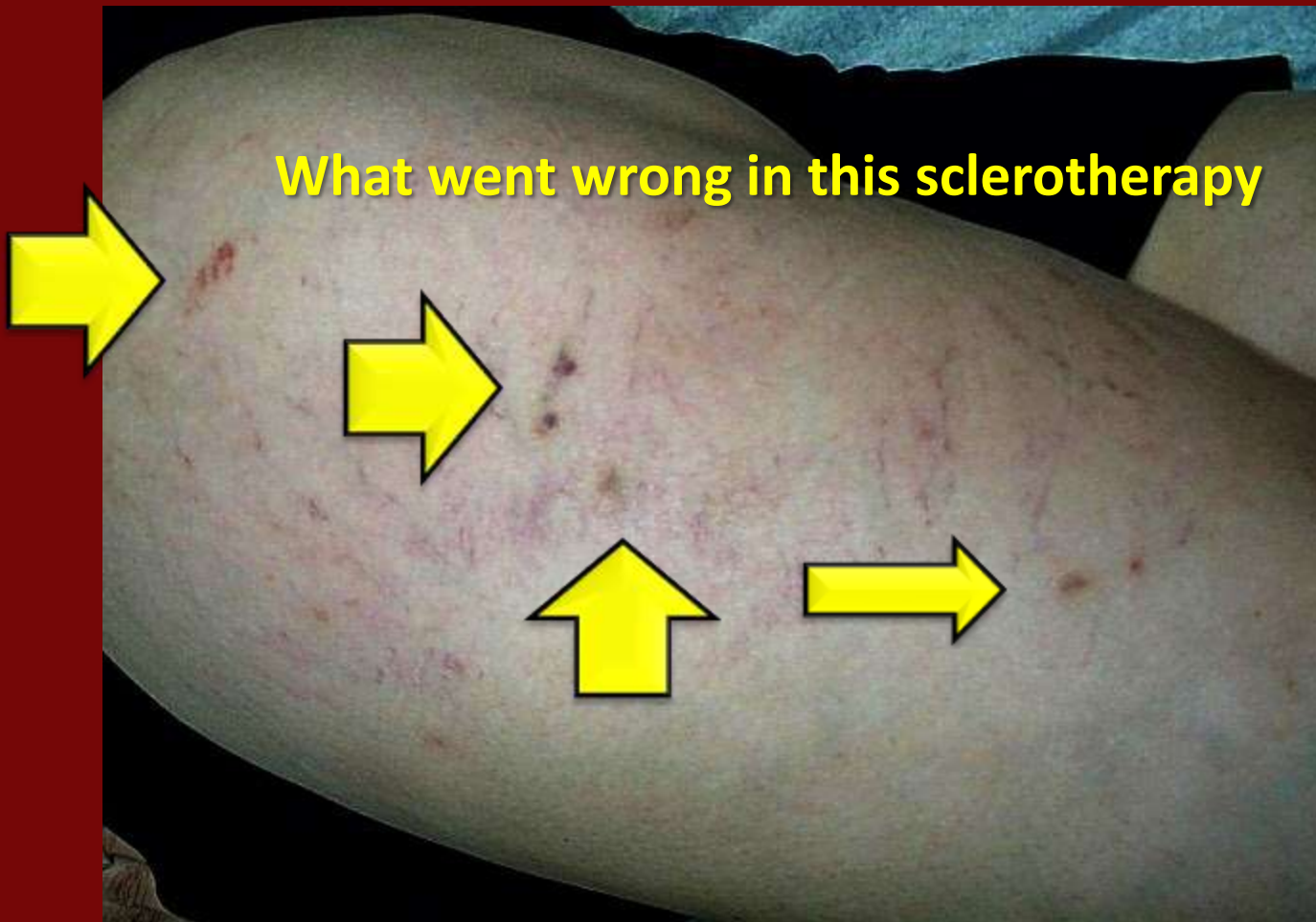

Copavin Sclerotherapy Seminars

Case No 7

5

Answers :





Case No 8

What went wrong in this sclerotherapy

Open bulge and
hyperpigmentated





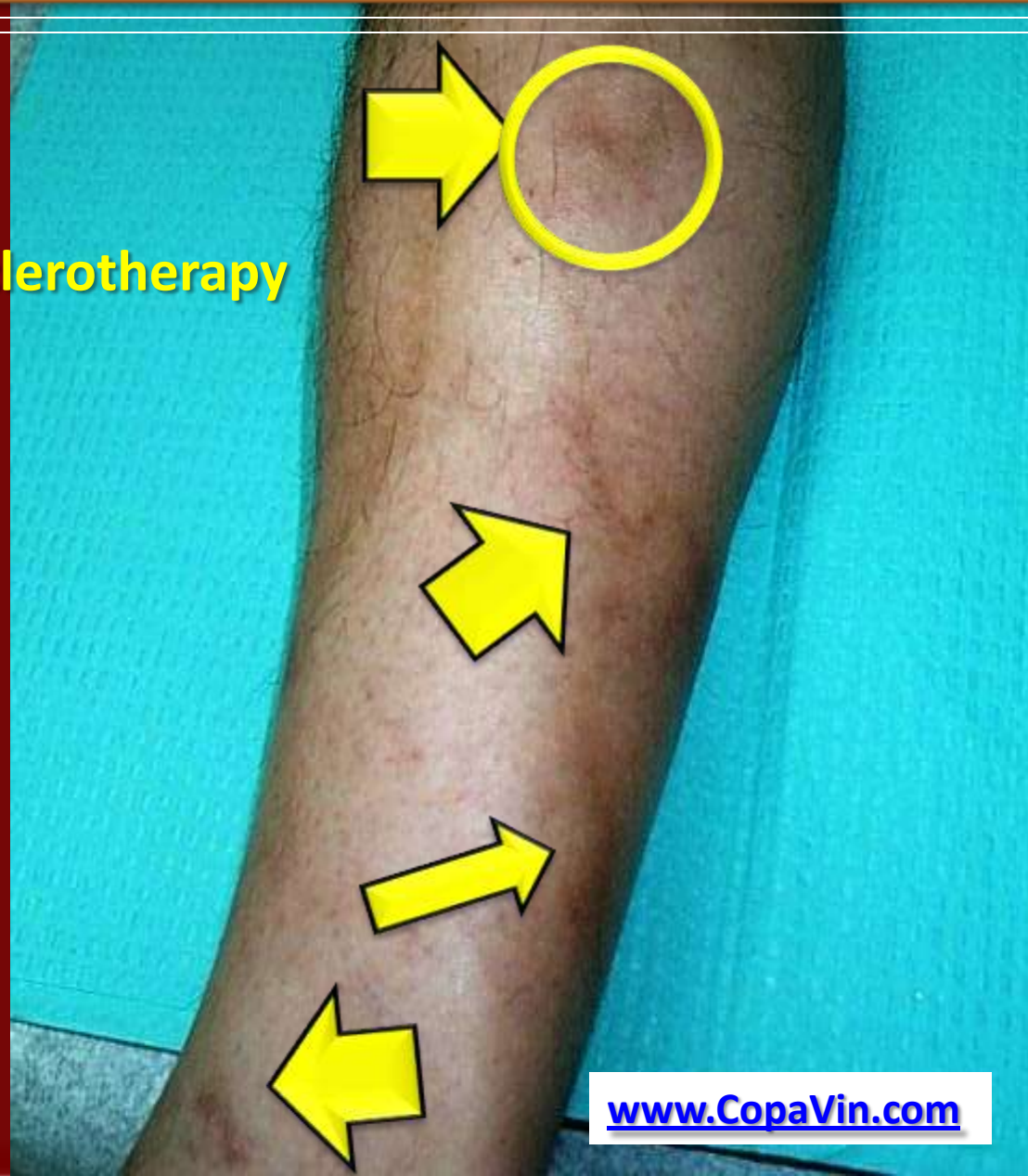

Copavin Sclerotherapy Seminars

Case No 8

5

Answers : _____







Study this Case



It has 3 mistakes, try to identify them





Copavin Sclerotherapy Seminars

Case No 9

What went wrong in
this sclerotherapy





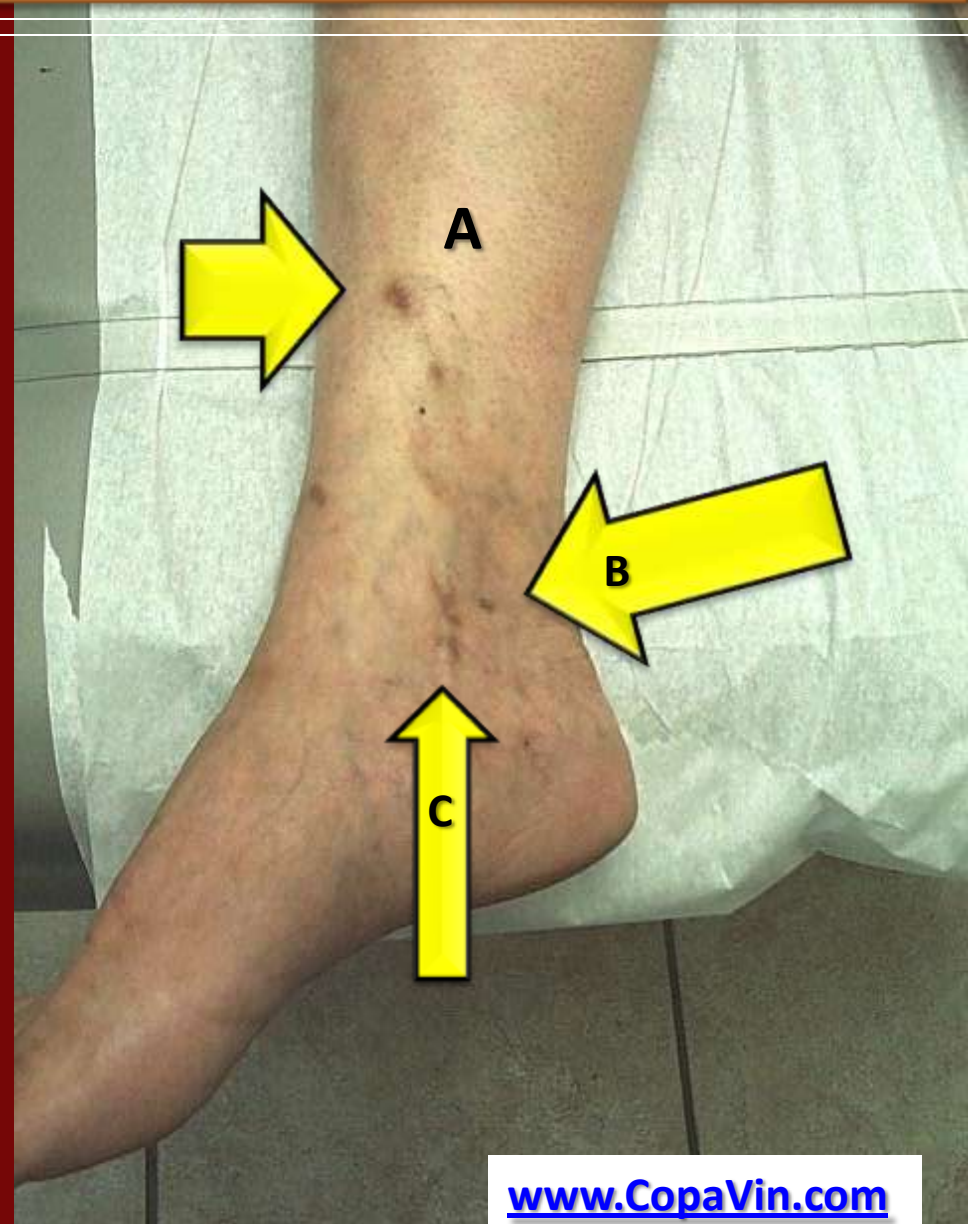

Copavin Sclerotherapy Seminars

Case No 9

5

Answers : _____





Copavin Sclerotherapy Seminars

Case No 10

What went wrong in, this sclerotherapy





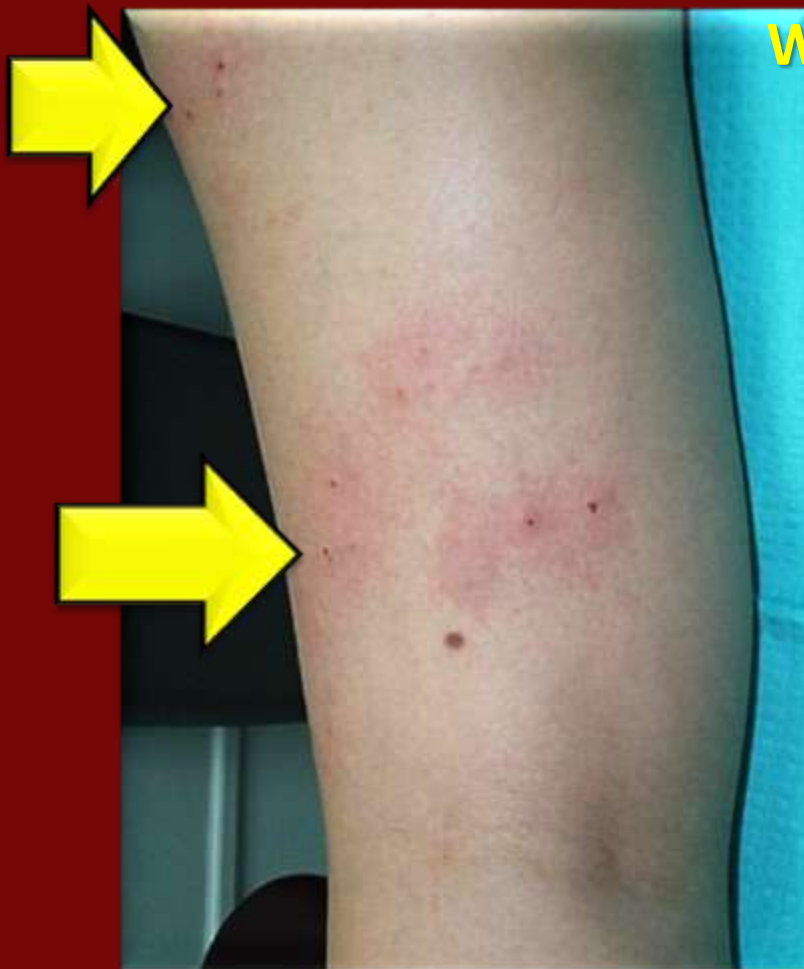

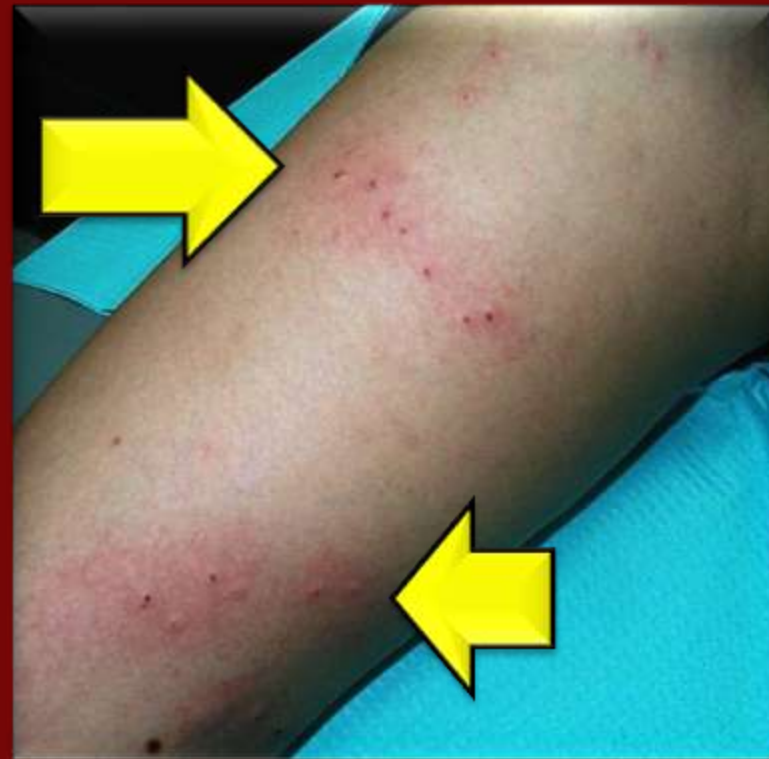



Copavin Sclerotherapy Seminars

Case No 10

5

Answers : _____







Case No 11

How many
affected areas
does this
photos
Show ?



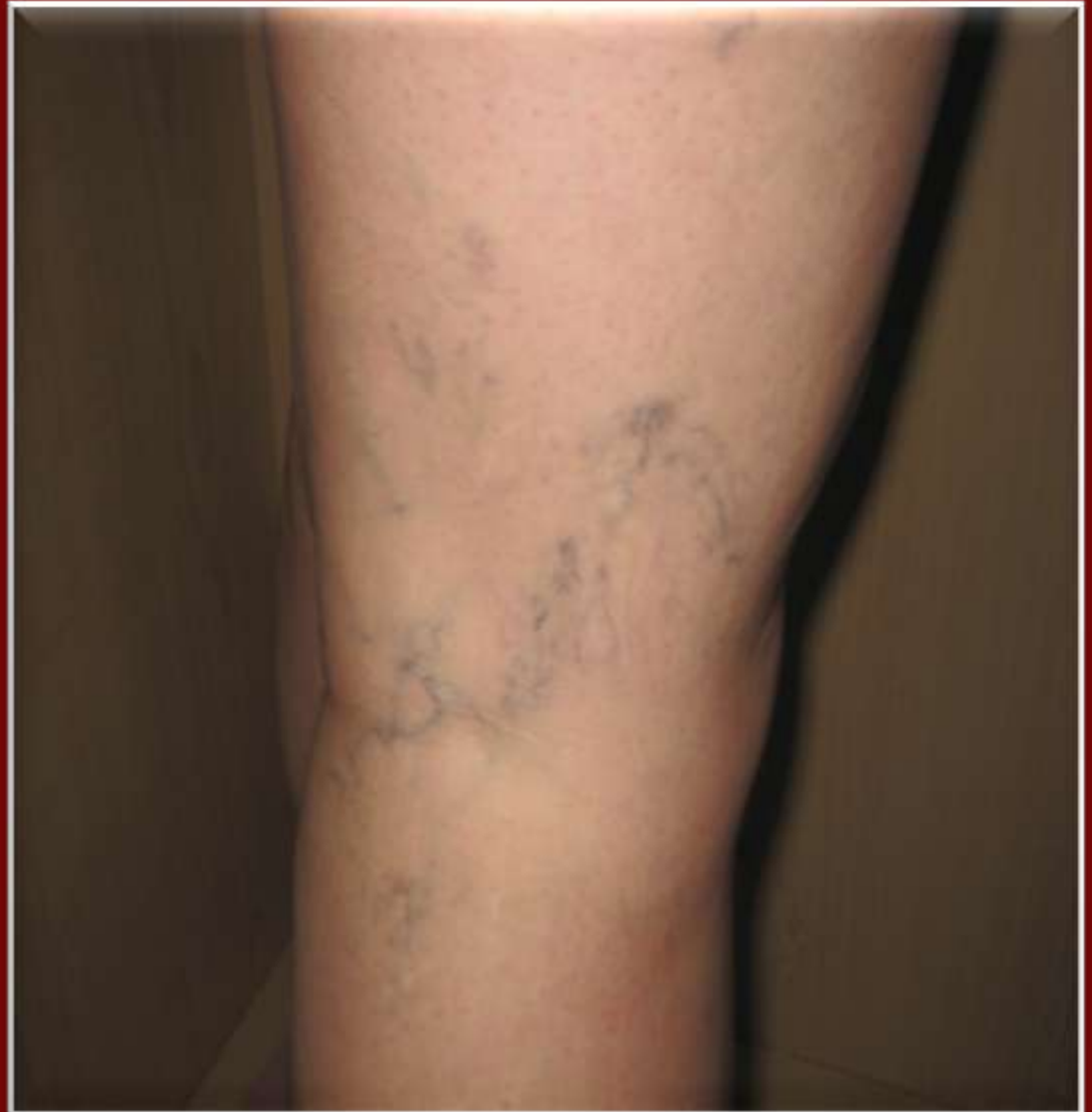

Case No 12

What will be the estimate of therapies that this patient could have, if no other diagnostic interfears ?



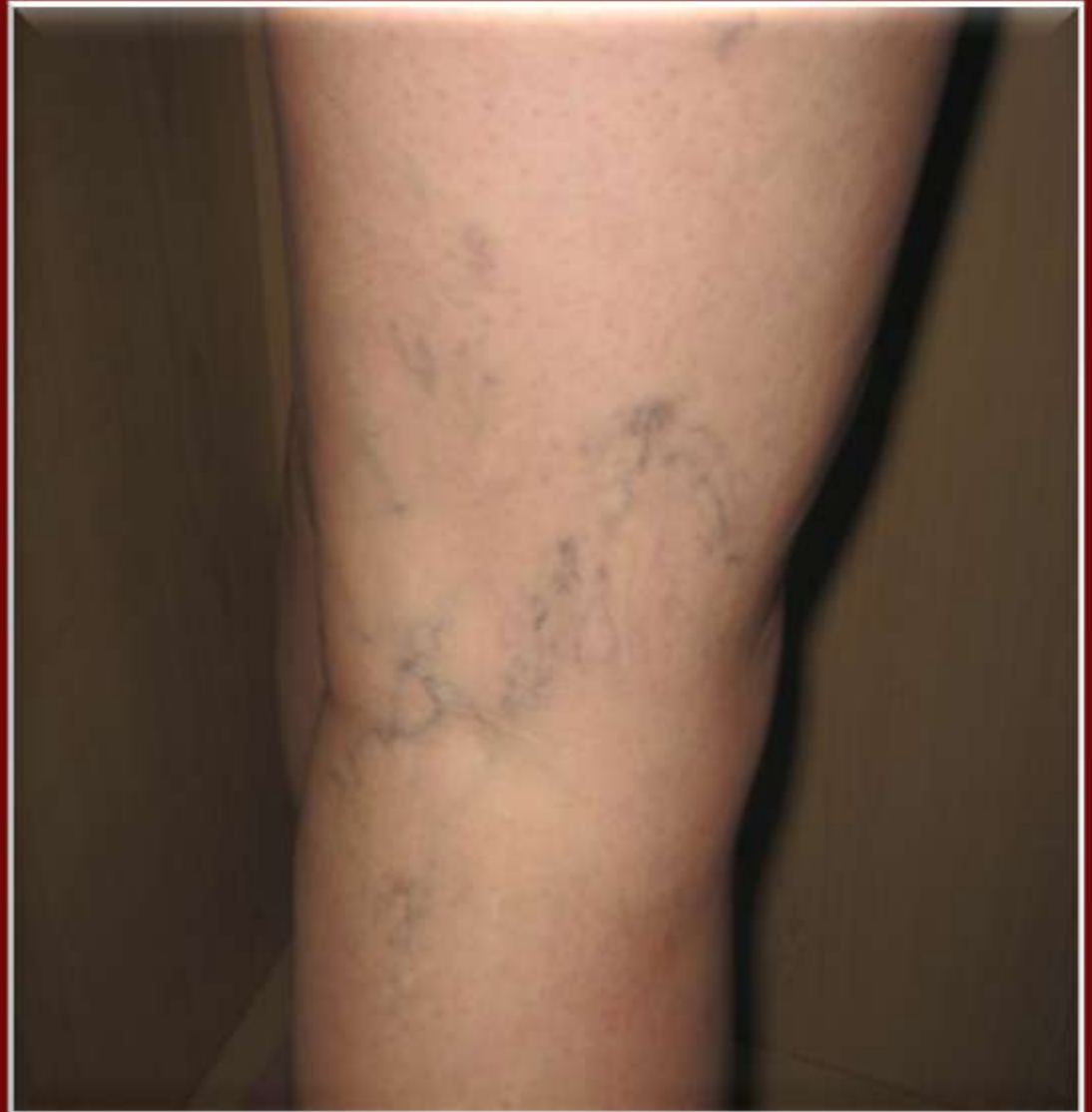

Case No 11



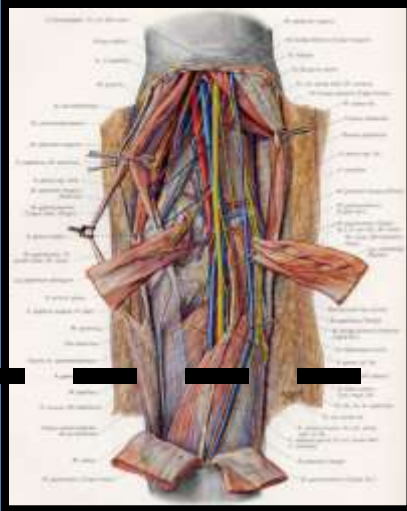

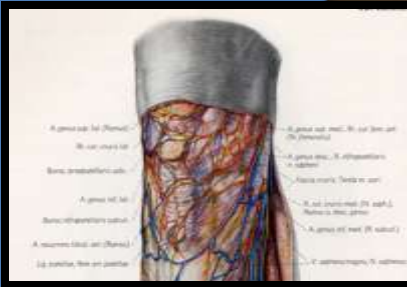

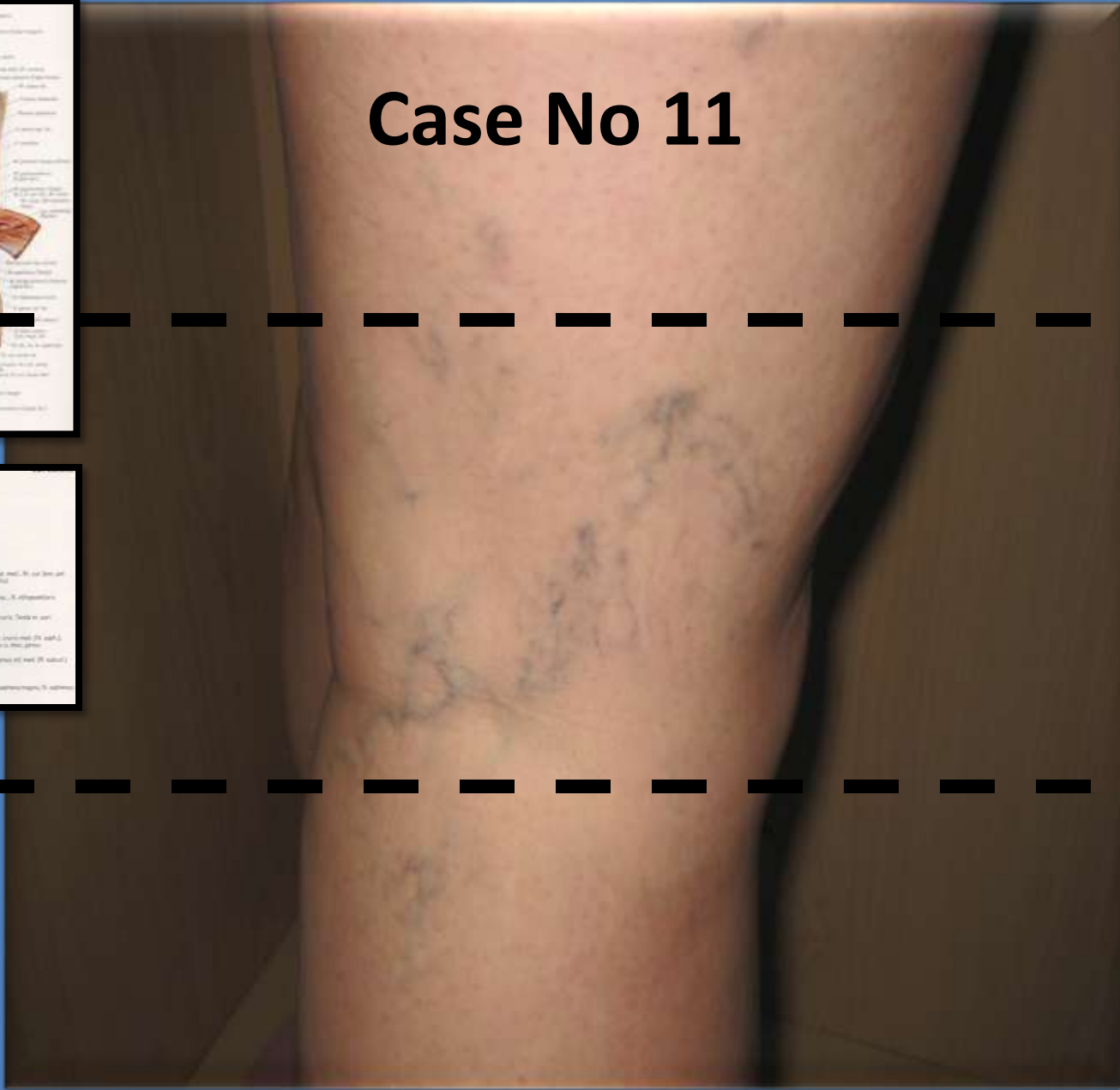

Sample Area No 2

Case No 11

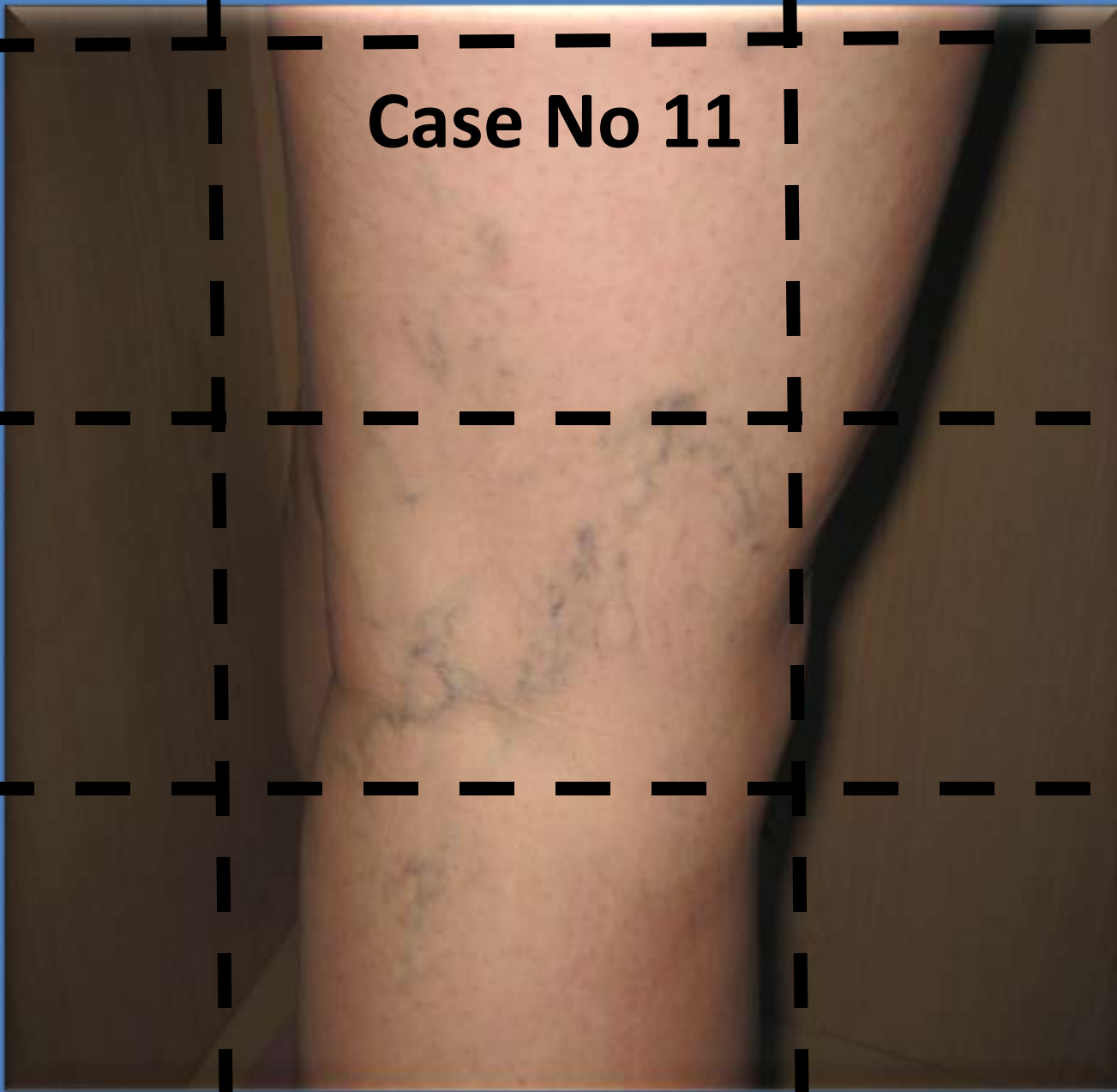

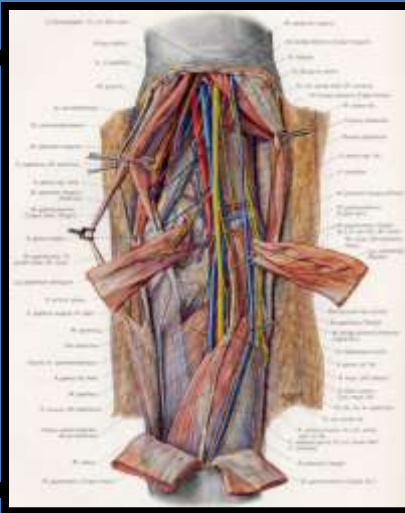

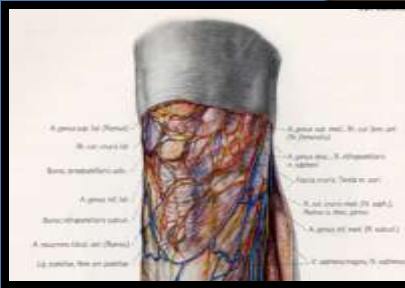

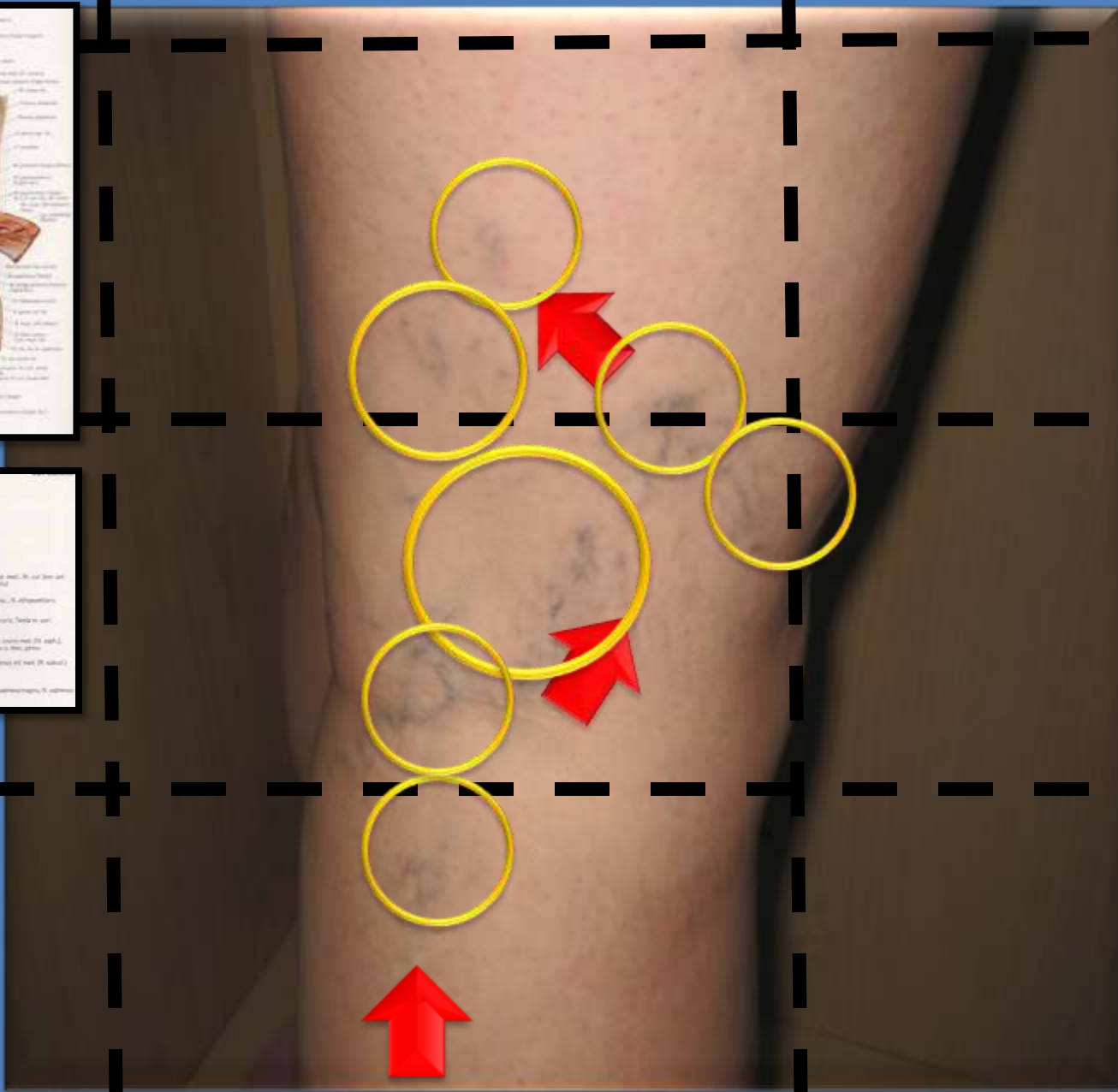

We evaluate each important perforator that may be affected .



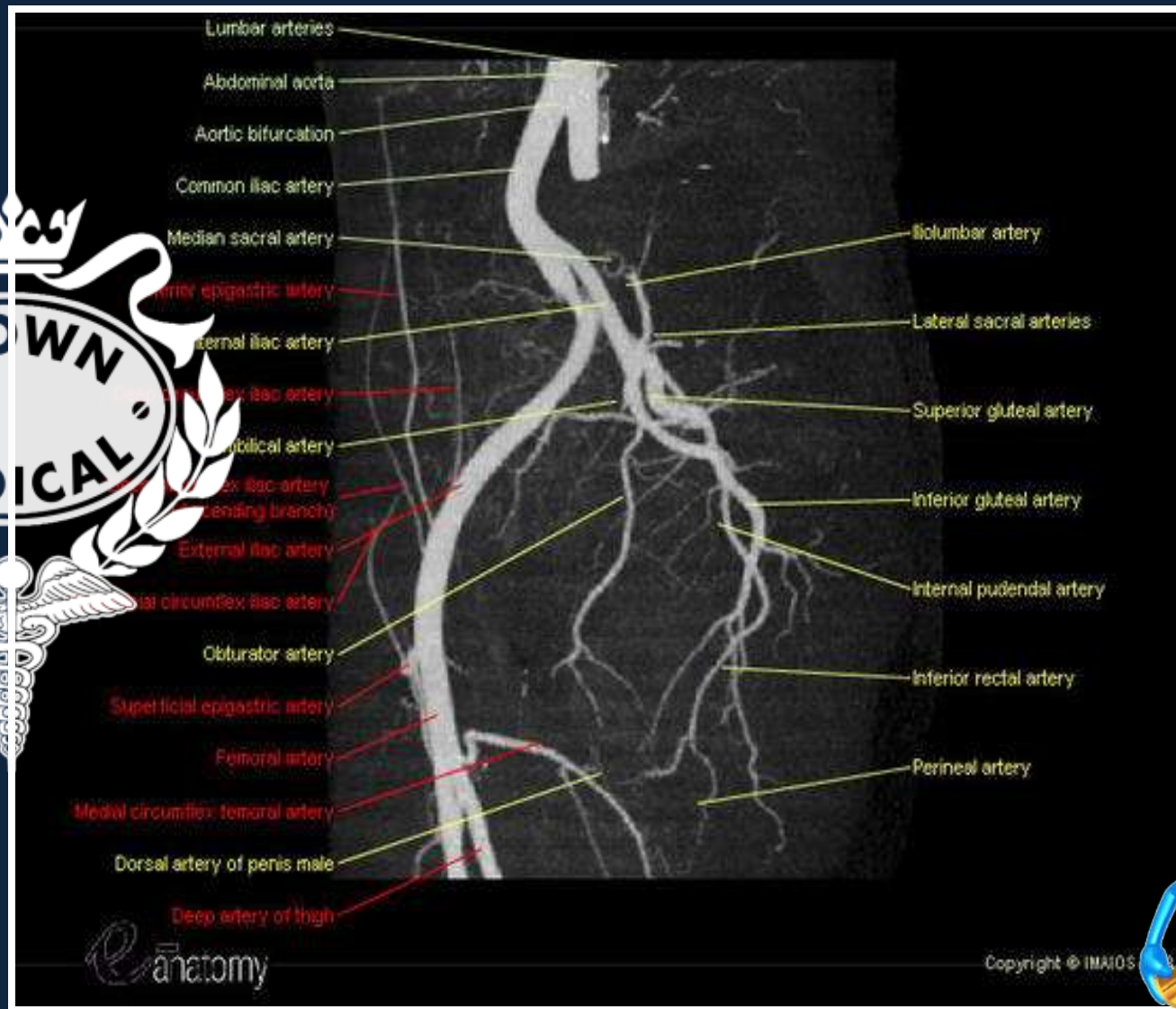

The Anatomy of the affected areas





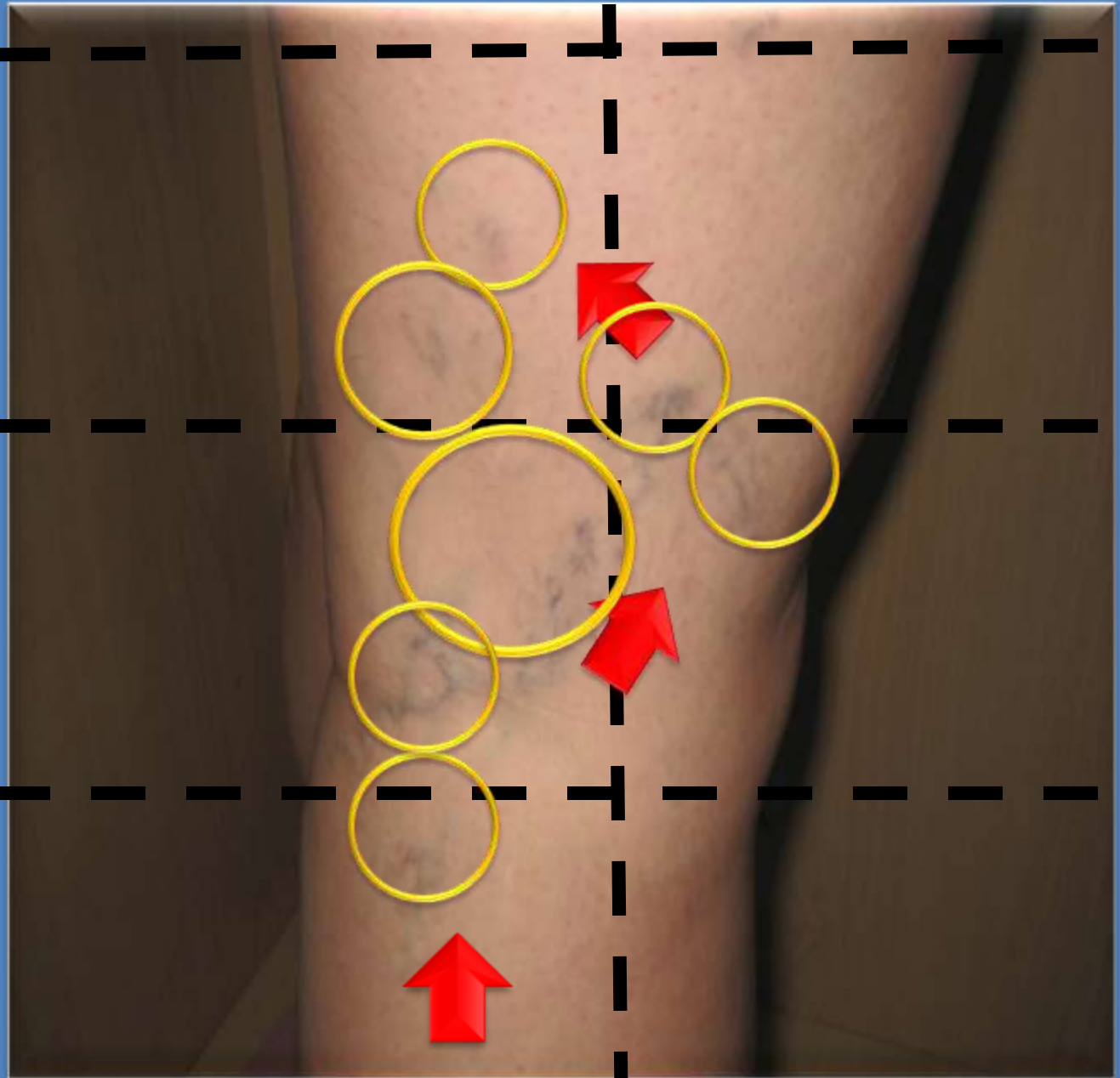



Copavin Sclerotherapy Seminars

Case No 11

5

Answers :







Copavin Sclerotherapy Seminars

Case No 12 (estimate)

5

Answers : _____





Case No 13

Where would
your Start by ?

Why would
you start by
that point ?





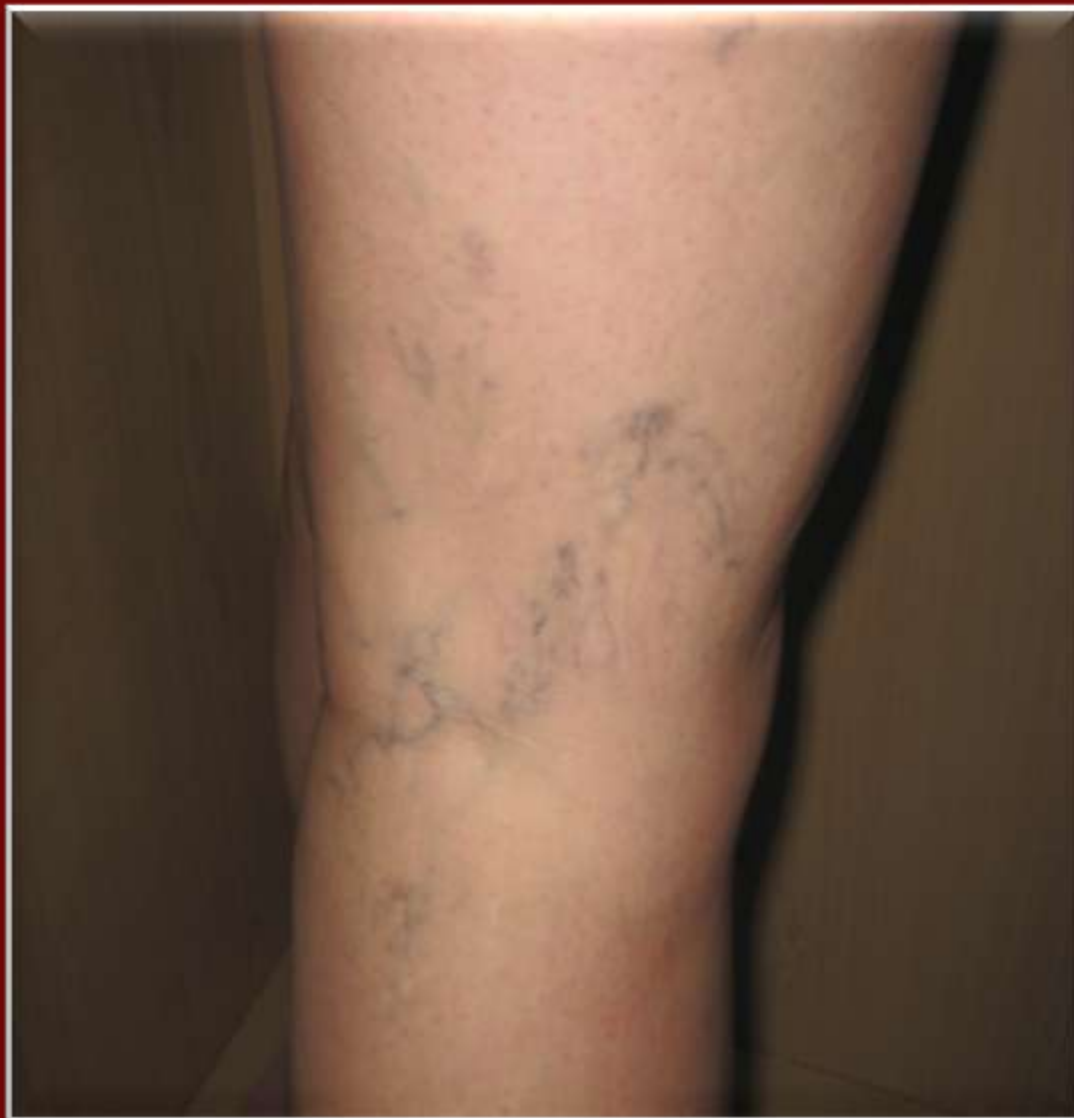

Copavin Sclerotherapy Seminars

Case No 13

5

Answers : _____





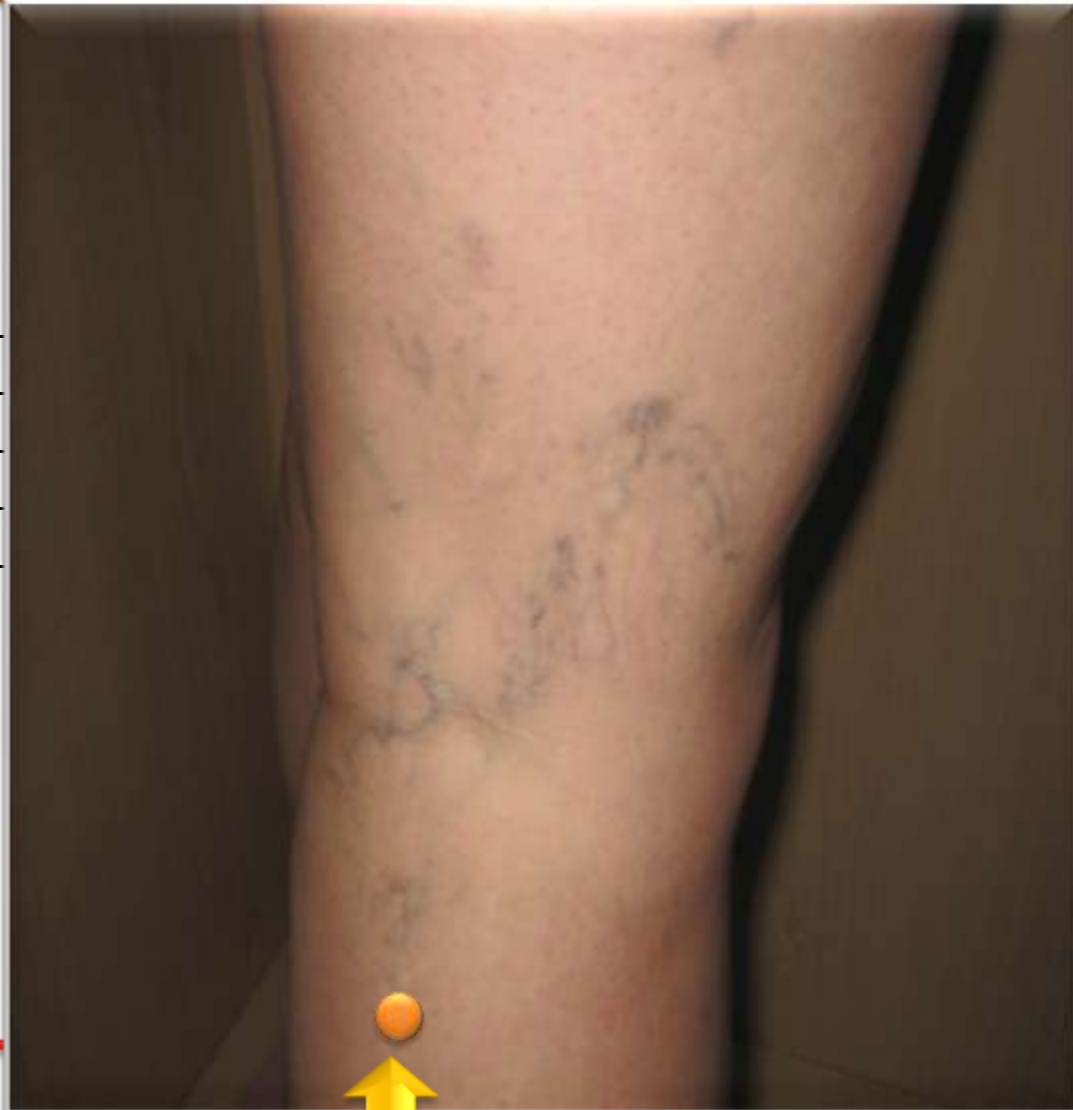

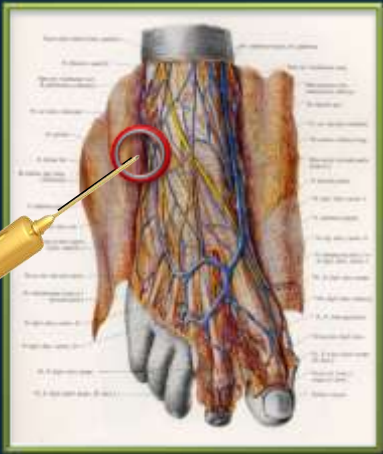

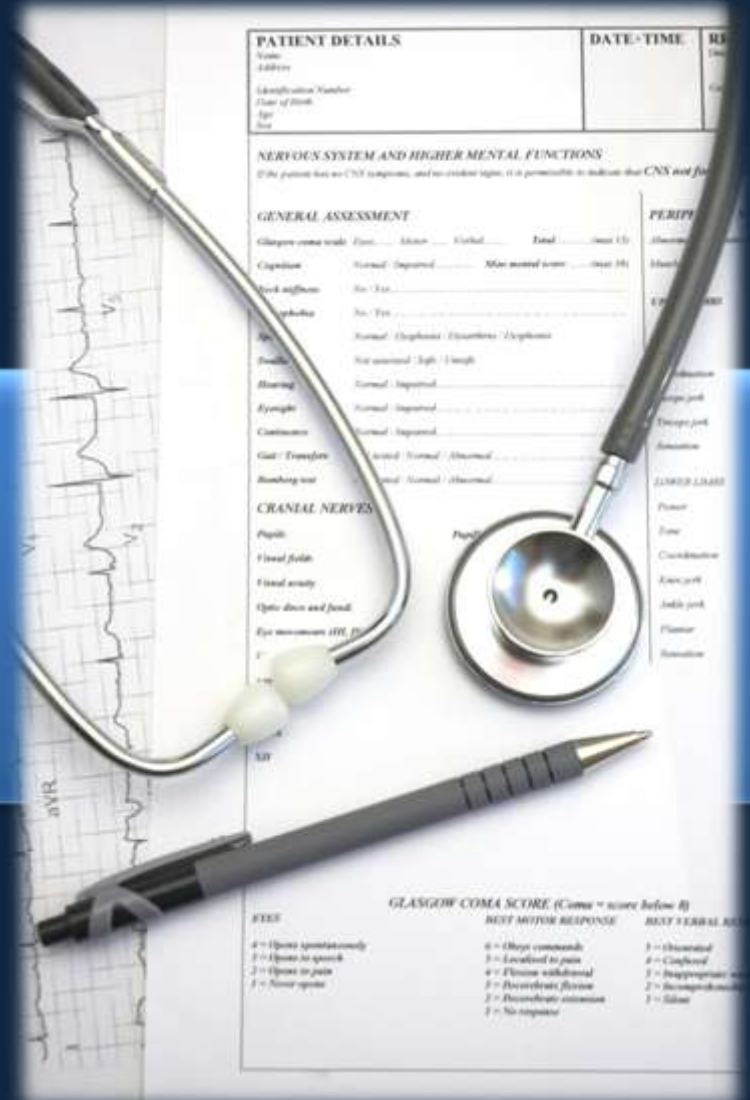

Medication ?





What concentration should I use ?

Case No 14

Base on the following condition

Two friend, of the same age , with the same venous characteristic, Come two your office , one is white skin very fair , and the other woman is light black skin

What concentration will you use ?







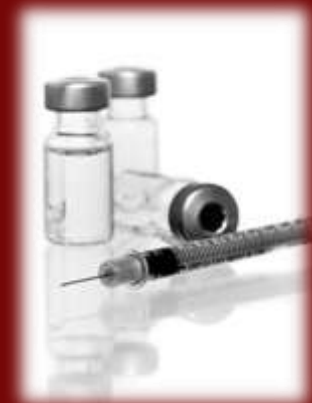

Copavin Sclerotherapy Seminars

Case No 14

5

Answers :



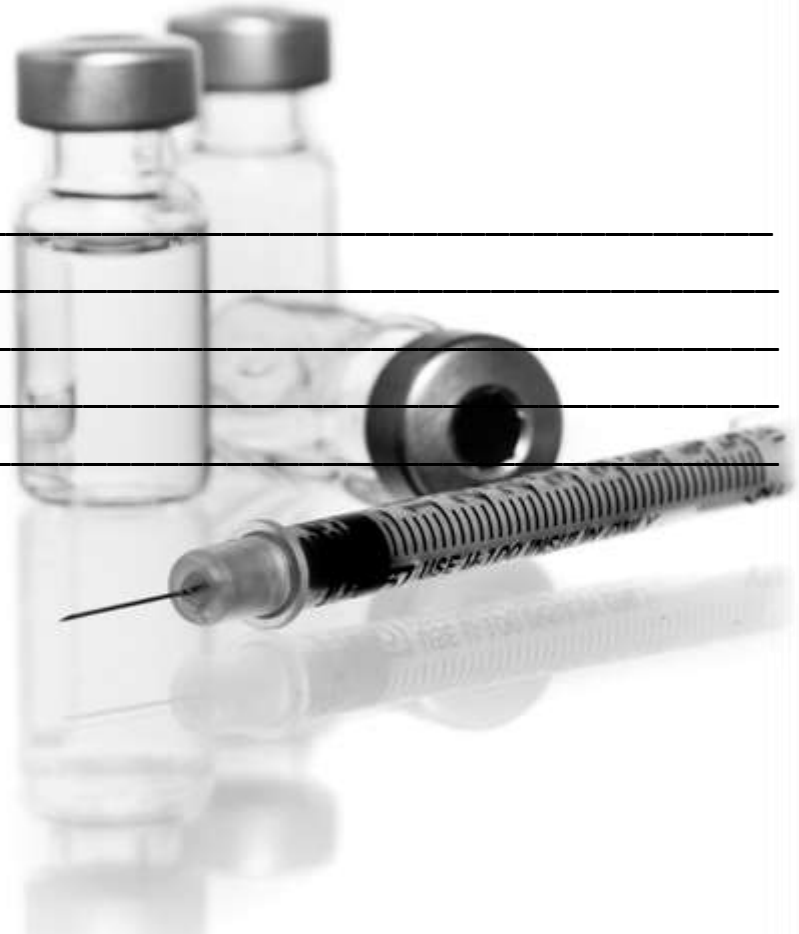

What are the requirement to bill to Medicare ?

Case No 15

If you were to bill to Insurance Co, and Medicare, what is the name of the document that you must check , in order to determine that the patient Could qualifies to receive Payment ?





Copavin Sclerotherapy Seminars

Case No 15

5

Answers : _____



What is an ABN of Medicare

Case No 16

What is the objective of Medicare document called the ABN (advance beneficiary notice) , Does it protect the Dr ?





Copavin Sclerotherapy Seminars

Case No 16

5

Answers : _____



End of Part I

To receive part II , please , email Part I, with your Student Number, repeat , the above for the rest of the 5 part section of the Advanced Course.



Sclerotherapy Seminar by CopaVin