#### Vein Mapping Evaluation System



Crown Medical

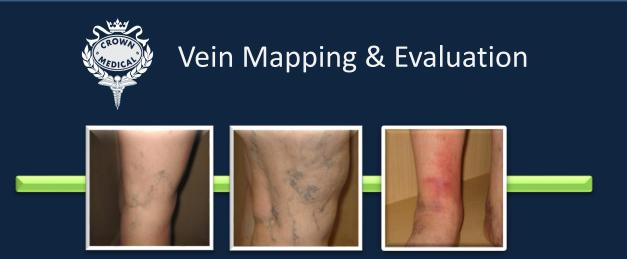



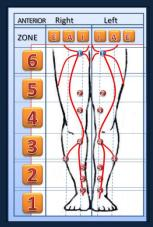



#### Vein Evaluation Mapping for Sclerotherapy

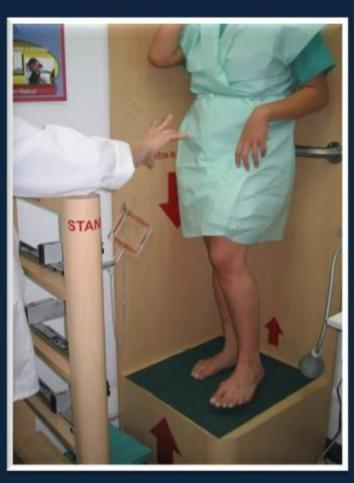

Objective: To Determine

- **✓** Location
- **✓** Extension
- √ Characteristics , Classification
- **✓ Prior Problems**
- ✓ Symptoms and Stage
- ✓ Management of the Therapy

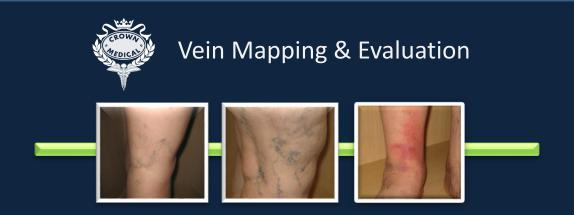

It serves as a communication vehicle, between all parts in the Sclerotherapy Process





#### Give answers to



What are the areas of concern in the treatment.



By what area should we start, and why?







What type of medication to use in the case



How many therapies, could the patient require



For Billing Purpose

Where was the therapy performed What veins were involved What was the extent of the therapy





#### Venous Map Code Structure





# The Vein Map Code

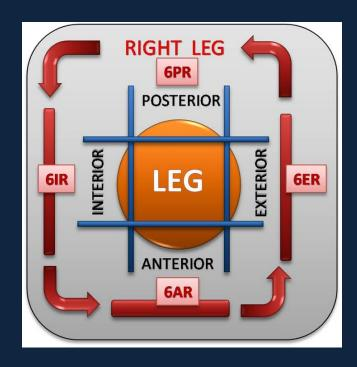



# 1st The leg is divide around, into four areas

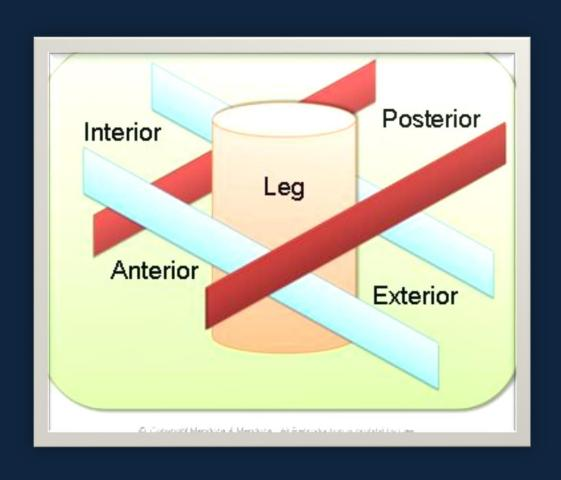

#### The leg is divide around, into four areas

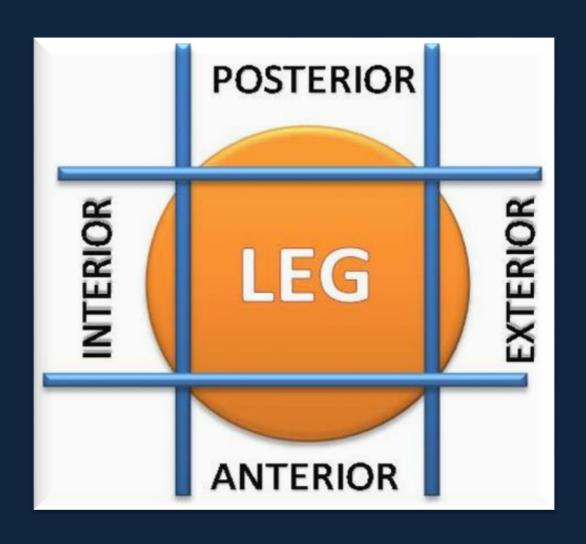

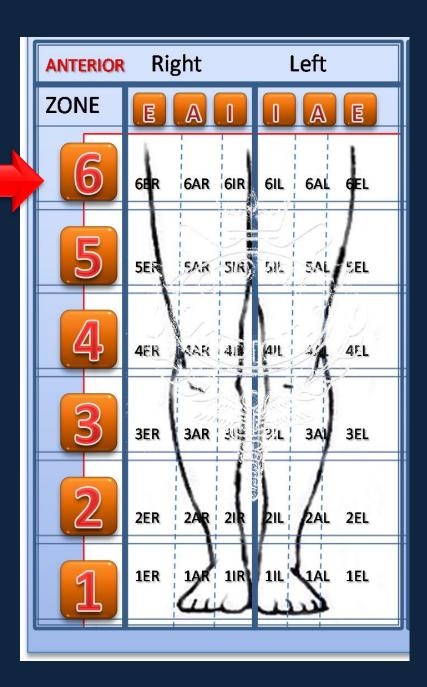

#### 2nd

The extremity is divide from Bottom to top into 6 areas

## Right Leg

## Left Leg



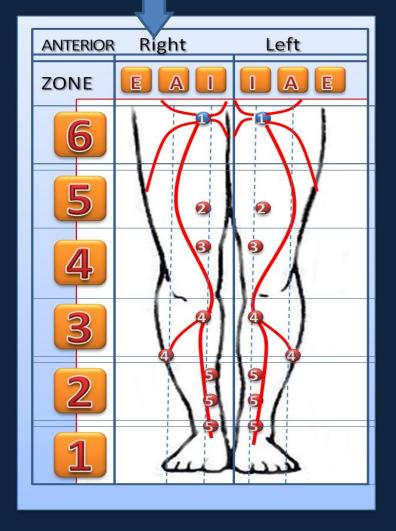

3rd

Each area corresponds to a different perforator



#### 1<sup>st</sup> Bottom to Top

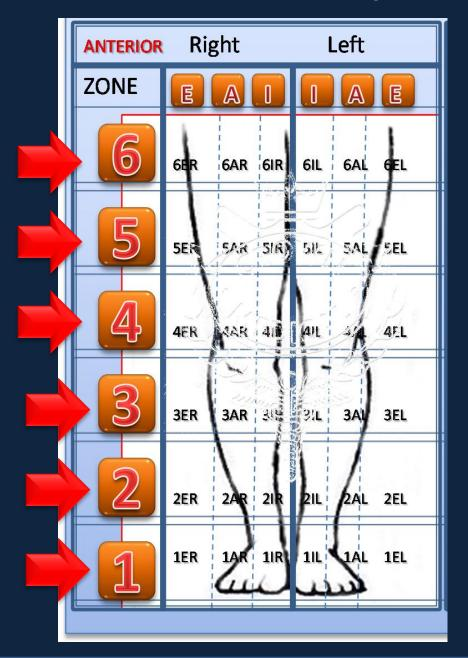

#### 2<sup>nd</sup> Around

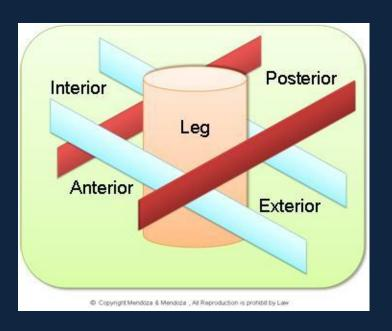

#### 3er Right And Left

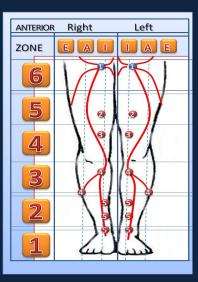



#### **Code Structure is very easy**

1<sup>st</sup> digit corresponds to the Zone (from 1 to 6)







#### **Code Structure is very easy**

# 2<sup>nd</sup> digit, is a letter, that corresponds to one of the areas Around the leg

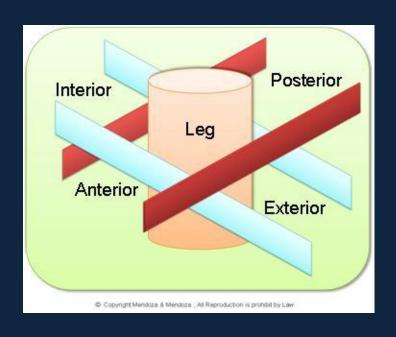

I = Interior

**P = Posterior** 

A = Anterior

**E** = Exterior



#### **Code Structure is very easy**

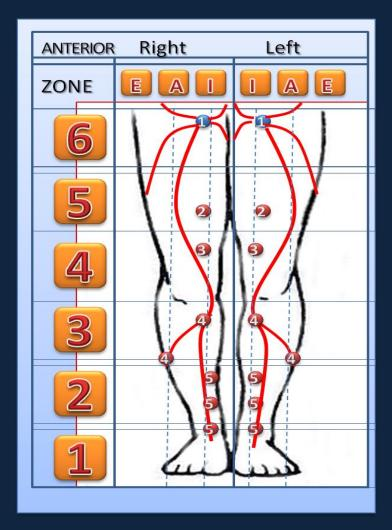

3<sup>er</sup> digit a letter, corresponds to a leg, (R for Right, L left)

R = Right L = left

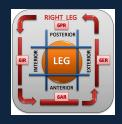

# The Vein Map Code



3AR

5<sub>I</sub>L

4EL

6PR

1AR

www.CopaVin.com

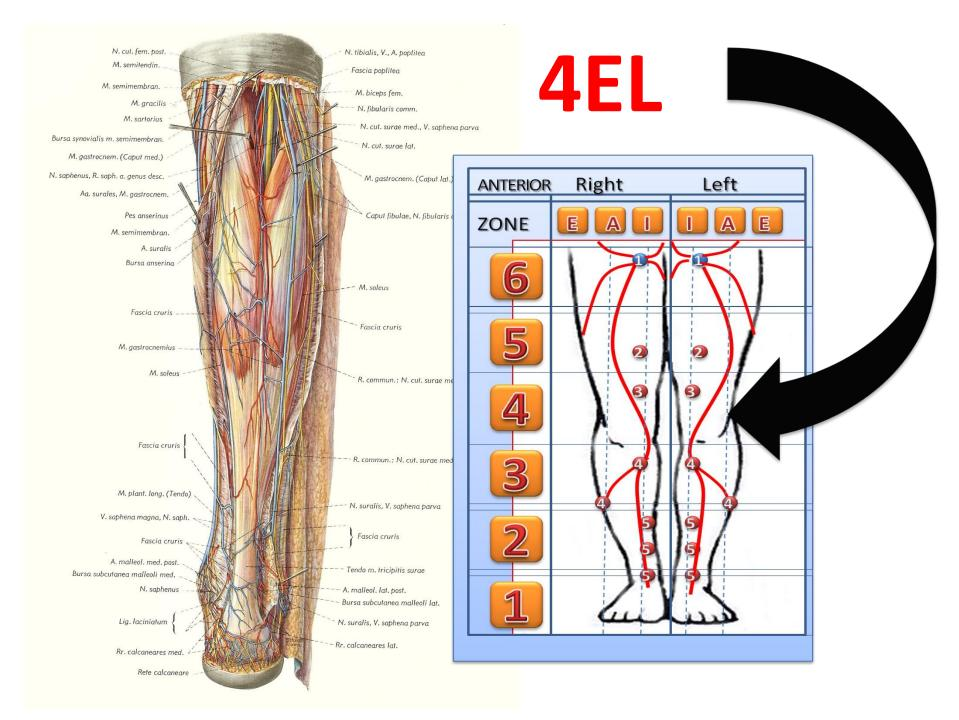



#### **The 48 Areas & Their Codes**

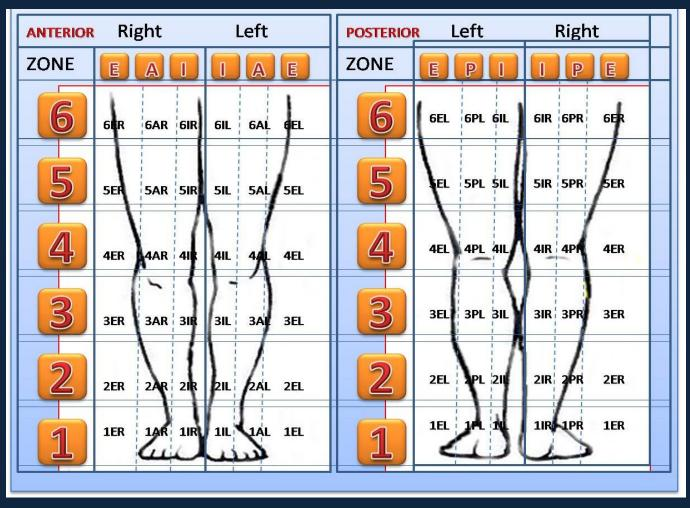



#### Vein Mapping Evaluation System

#### Start Evaluation

## We evaluate each important perforator that may be affected, and provoke those varicose veins

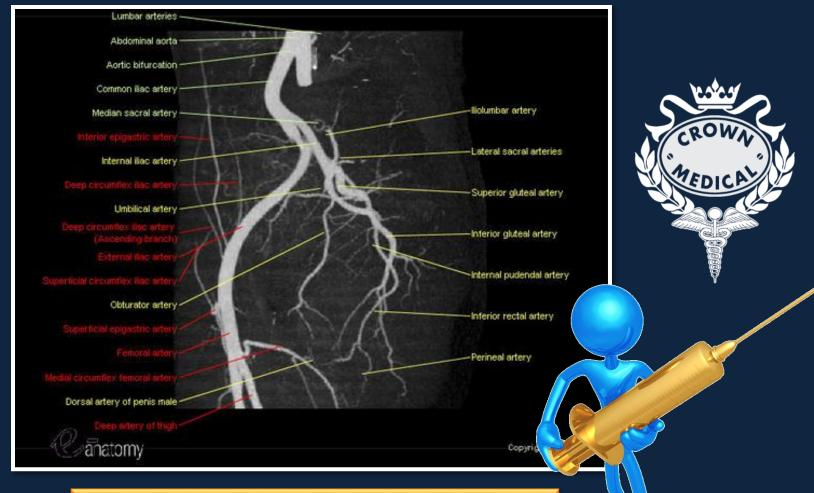

The Anatomy of the affected areas













